



*...going one step further*



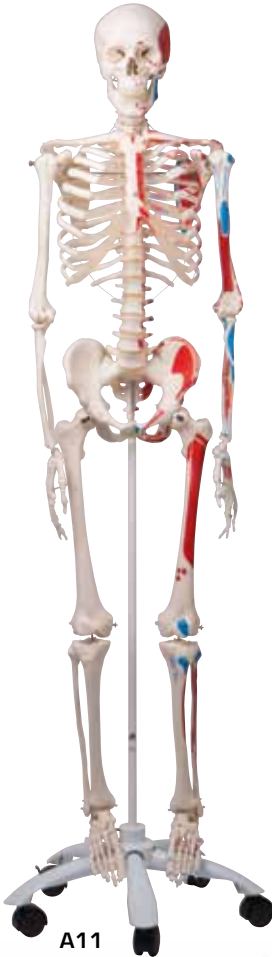

**A11**



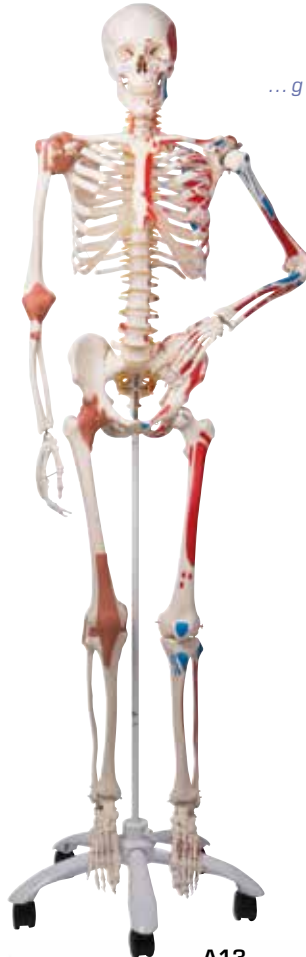

**A13**



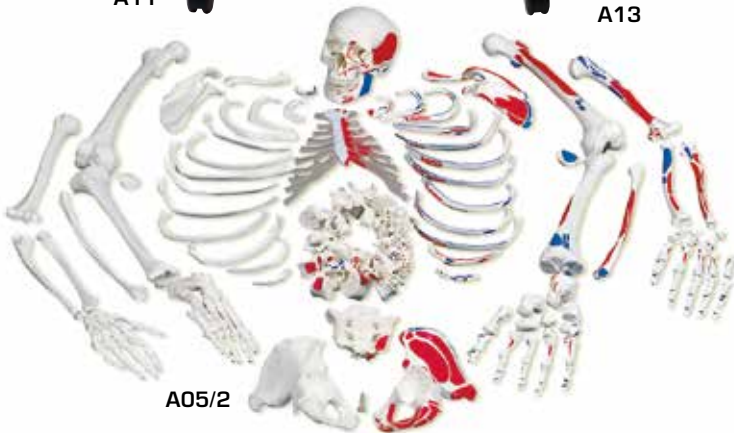

**A05/2**

**A05/2**  
(1020158)

**A11**  
(1020173)

**A13**  
(1020176)



# A05/2, A11, A13 (1020158, 1020173, 1020176)

**Latin**

**English**

**OSSA / BONES / KNOCHEN / HUESOS / OSSOS / OS / OSSA / Кости / 骨头**

**Cranium / Skull / Schädel / Cráneo / Crânio / Crâne / Cranio / Череп / 头颅**

**A05/2, A11, A13:**

- 1 Diploe
- 2 Clivus
- 3 Fossa temporalis
- 4 Arcus zygomaticus
- 5 Fossa infratemporalis
- 6 Fossa pterygopalatina
- 7 Foramen jugulare
- 8 Foramen lacerum
- 9 Foramen palatinum majus
- 10 Fossa incisiva
- 11 Canalis incisivi
- 12 Septum nasi osseum
- 13 Apertura piriformis
- 14 Concha nasalis media
- 15 Foramen ethmoidale anterius
- 16 Foramen ethmoidale posterius
- 17 Fossa sacci lacrimalis
- 18 Fissura orbitalis superior
- 19 Fissura orbitalis inferior
- 20 Os occipitale
- 21 Foramen magnum
- 22 Sulcus sinus petrosi inferioris
- 23 Tuberculum pharyngeum
- 24 Squama occipitalis
- 25 Condylus occipitalis
- 26 Canalis condylaris
- 27 Canalis nervi hypoglossi
- 28 Incisura jugularis
- 29 Protuberantia occipitalis externa
- 30 Linea nuchalis suprema
- 31 Linea nuchalis superior
- 32 Linea nuchalis inferior
- 33 Protuberantia occipitalis interna
- 35 Sulcus sinus transversi
- 36 Sulcus sinus sigmoidei
- 37 Os sphenoidale
- 38 Sella turcica
- 39 Tuberculum sellae
- 40 Fossa hypophysialis
- 41 Dorsum sellae
- 42 Processus clinoides posterior
- 43 Sulcus caroticus
- 44 Ala minor ossis sphenoidalis
- 45 Canalis opticus
- 46 Ala major ossis sphenoidalis
- 47 Crista infratemporalis
- 48 Foramen rotundum

**A05/2, A11, A13:**

- 1 Diploe
- 2 Clivus
- 3 Temporal fossa
- 4 Zygomatic arch
- 5 Infratemporal fossa
- 6 Pterygopalatine fossa
- 7 Jugular foramen
- 8 Foramen lacerum
- 9 Greater palatine foramen
- 10 Incisive fossa
- 11 Incisive canals
- 12 Bony nasal septum
- 13 Piriform aperture
- 14 Middle nasal concha
- 15 Anterior ethmoidal foramen
- 16 Posterior ethmoidal foramen
- 17 Fossa for lacrimal sac
- 18 Superior orbital fissure
- 19 Inferior orbital fissure
- 20 Occipital bone
- 21 Foramen magnum
- 22 Groove for inferior petrosal sinus
- 23 Pharyngeal tubercle
- 24 Squamous part of occipital bone
- 25 Occipital condyle
- 26 Condylar canal
- 27 Hypoglossal canal
- 28 Jugular notch
- 29 External occipital protuberance
- 30 Highest nuchal line
- 31 Superior nuchal line
- 32 Inferior nuchal line
- 33 Internal occipital protuberance
- 35 Groove of transverse sinus
- 36 Groove of sigmoid sinus
- 37 Sphenoid
- 38 Sella turcica
- 39 Tuberculum sellae
- 40 Hypophysial fossa
- 41 Dorsum sellae
- 42 Posterior clinoid process
- 43 Carotid sulcus
- 44 Lesser wing of sphenoid
- 45 Optic canal
- 46 Greater wing of sphenoid
- 47 Infratemporal crest
- 48 Foramen rotundum

# A05/2, A11, A13 (1020158, 1020173, 1020176)

49	Foramen ovale	49	Foramen ovale
50	Foramen spinosum	50	Foramen spinosum
51	Sulcus tubae auditivae	51	Sulcus of auditory tube
52	Processus pterygoideus	52	Pterygoid process
53	Lamina lateralis processu pterygoideus ossis sphenoidalis	53	Lateral plate of pterygoid process
54	Lamina medialis processu pterygoideus ossis sphenoidalis	54	Medial plate of pterygoid process
55	Hamulus pterygoideus	55	Pterygoid hamulus
56	Fossa pterygoidea	56	Pterygoid fossa
57	Canalis pterygoideus	57	Pterygoid canal
58	Os temporale	58	Temporal bone
59	Margo superior partis petrosae ossis temporalis	59	Superior border of petrosus part
60	Processus mastoideus	60	Mastoid process
61	Incisura mastoidea	61	Mastoid notch
62	Foramen mastoideum	62	Mastoid foramen
63	Canalis caroticus	63	Carotid canal
64	Canalis musculotubarius	64	Musculotubal canal
65	Tegmen tympani	65	Tegmen tympani
66	Eminentia arcuata	66	Arcuate eminence
67	Hiatus canalis nervi petrosi majoris	67	Hiatus for greater petrosal nerve
68	Sulcus nervi petrosi majoris	68	Groove for greater petrosal nerve
69	Impressio trigeminalis	69	Trigeminal impression
70	Sulcus sinus petrosi superioris	70	Groove for superior petrosal nerve
71	Porus acusticus internus	71	Internal acoustic opening
72	Processus styloideus	72	Styloid process
73	Foramen stylo mastoideum	73	Stylomastoid foramen
74	Meatus acusticus externus	74	External acoustic opening
75	Processus zygomaticus	75	Zygomatic process
76	Fossa mandibularis	76	Mandibular fossa
77	Tuberculum articulare ossis temporalis	77	Articular tubercle of temporal bone
78	Os parietale	78	Parietal bone
79	Sutura coronalis	79	Coronal suture
80	Linea temporalis inferior	80	Inferior temporal line
81	Sulcus sinus sagittalis superioris	81	Groove for superior sagittal sinus
83	Os frontale	83	Frontal bone
84	Glabella	84	Glabella
85	Spina nasalis posterior	85	Posterior nasal spine
86	Processus frontalis	86	Frontal process
87	Crista frontalis	87	Frontal crest
88	Foramen caecum	88	Foramen caecum
89	Sinus frontalis	89	Frontal sinus
90	Os ethmoidale	90	Ethmoid
91	Lamina cribrosa ossis ethmoidalis	91	Cribiform plate of ethmoid
92	Crista galli	92	Crista galli
93	Concha nasalis inferior	93	Inferior nasal concha
94	Os lacrimale	94	Lacrimal bone
95	Os nasale	95	Nasal bone
96	Vomer	96	Vomer
97	Maxilla	97	Maxilla
98	Foramen infraorbitale	98	Infra-orbital foramen
99	Fossa canina	99	Canine fossa

# A05/2, A11, A13 (1020158, 1020173, 1020176)

100	Incisura nasalis	100	Nasal notch
101	Spina nasalis anterior	101	Anterior nasal spine
102	Tuber maxillae	102	Maxillary tuberosity
103	Processus palatinus maxillae	103	Palatine process of maxilla
104	Os incisivum	104	Incisive bone
105	Processus alveolaris maxillae	105	Alveolar process of maxilla
106	Os palatinum	106	Palatine bone
107	Lamina horizontalis ossis palatini	107	Horizontal plate of palatine bone
108	Os zygomaticum	108	Zygomatic bone
109	Facies temporalis ossis zygomatici	109	Temporal surface of zygomatic bone
110	Processus zygomaticus	110	Zygomatic process
111	Foramen zygomaticoorbitale	111	Zygomatico-orbital foramen
112	Foramen zygomaticofaciale	112	Zygomaticofacial foramen
113	Foramen zygomaticotemporale	113	Zygomaticotemporal foramen
114	Mandibula	114	Mandible
115	Corpus mandibulae	115	Body of mandible
116	Basis mandibulae	116	Base of mandible
117	Protuberantia mentalis	117	Mental protuberance
117a	Tuberculum mentale	117a	Mental tubercle
118	Spina mentalis	118	Mental spine
119	Foramen mentale	119	Mental foramen
120	Linea obliqua	120	Oblique line
121	Fossa digastrica	121	Digastric fossa
122	Linea mylohyoidea	122	Mylohyoid line
123	Fovea sublingualis	123	Sublingual fossa
124	Fovea submandibularis	124	Submandibular fossa
125	Pars alveolaris	125	Alveolar part
125a	Arcus alveolaris	125a	Alveolar arch
126	Juga alveolaria	126	Alveolar yokes
127	Septa interalveolaria	127	Interalveolar septa
128	Ramus mandibulae	128	Ramus of mandible
129	Angulus mandibulae	129	Angle of mandible
130	Caput mandibulae	130	Head of mandible
131	Collum mandibulae	131	Neck of mandible
132	Fovea pterygoidea	132	Pterygoid fovea
133	Processus coronoideus	133	Coronoid process
134	Incisura mandibulae	134	Mandibular notch
135	Foramen mandibulae	135	Mandibular foramen
136	Lingula mandibulae	136	Lingula
138	Sulcus mylohyoideus	138	Mylohyoid groove
139	Os hyoideum	139	Hyoid bone
139a	Cornu minus	139a	Lesser horn
139b	Cornu majus	139b	Greater horn

# A05/2, A11, A13 (1020158, 1020173, 1020176)

**Columna vertebralis et Thorax / Vertebral column and Thorax / Wirbelsäule und Brustkorb /  
Columna vertebral y caja torácica / Colonne vertébrale et thorax / Coluna vertebral e tórax / Colonna  
vertebrale e gabbia toracica / Позвоночный столб и грудная клетка / 脊柱胸椎**

## A05/2, A11, A13:

CI-CVII Vertebrae cervicales  
ThI-ThXII Vertebrae thoracicae  
LI-LV Vertebrae lumbales  
142 Atlas  
142a Arcus anterior atlantis  
142b Tuberculum anterius  
142c Arcus posterior atlantis  
142d Sulcus arteriae vertebralis  
142e Tuberculum posterius  
142f Processus transversus  
143 Axis  
143a Dens axis  
146 Vertebra lumbalis  
146a Corpus vertebrae  
146b Arcus vertebrae  
146c Processus spinosus  
146d Processus articularis inferior  
146e Processus costalis  
146f Processus mammillaris  
147 Os sacrum  
147a Promontorium  
147b Tuberositas ossis sacri  
147c Foramina sacralia anteriora  
147d Lineae transversae  
147e Foramina sacralia posteriora  
147f Crista sacralis mediana  
147g Crista sacralis medialis  
147h Crista sacralis lateralis  
147i Hiatus sacralis  
147k Processus articularis superior  
148 Os coccygis  
148a Cornu coccygeum  
148b Vertebrae coccygeae I-IV  
149 Costae  
149a Caput costae  
149b Collum costae  
149c Tuberculum costae  
149d Tuberculum musculi scaleni anterioris  
149e Facies articularis tuberculi costae  
149f Angulus costae  
149g Corpus costae  
150 Sulcus costae  
153 Sternum  
153a Manubrium sterni  
153b Incisura jugularis  
153c Incisura clavicularis  
153d Incisura costalis II  
153e Angulus sterni, synchondrosis sternalis  
153f Corpus sterni  
153g Processus xiphoideus

## A05/2, A11, A13:

CI-CVII Cervical vertebrae  
ThI-ThXII Thoracic vertebrae  
LI-LV Lumbar vertebrae  
142 Atlas  
142a Anterior arch  
142b Anterior tubercle  
142c Posterior arch  
142d Groove for vertebral artery  
142e Posterior tubercle  
142f Transverse process  
143 Axis  
143a Dens  
146 Lumbar vertebra  
146a Vertebral body  
146b Vertebral arch  
146c Spinous process  
146d Inferior articular process  
146e Costal process  
146f Mammillary process  
147 Sacrum  
147a Promontory  
147b Sacral tuberosity  
147c Anterior sacral foramina  
147d Transverse ridges  
147e Posterior sacral foramina  
147f Median sacral crest  
147g Intermediate sacral crest  
147h Lateral sacral crest  
147i Sacral hiatus  
147k Superior articular process  
148 Coccyx  
148a Coccygeal cornu  
148b Coccygeal vertebrae I-IV  
149 Ribs  
149a Head  
149b Neck  
149c Tubercle  
149d Scalene tubercle  
149e Articular facet  
149f Angle  
149g Body  
150 Costal groove  
153 Sternum  
153a Manubrium of sternum  
153b Jugular notch  
153c Clavicular notch  
153d Costal notch II  
153e Sternal angle, sternal synchondrosis  
153f Body of sternum  
153g Xiphoid process

# A05/2, A11, A13 (1020158, 1020173, 1020176)

## A05/2, A11, A13:

- 154 Scapula
- 154a Spina scapulae
- 154b Acromion
- 154c Fossa supraspinata
- 154d Fossa infraspinata
- 154e Angulus superior
- 154f Angulus inferior
- 154g Margo lateralis

## A05/2, A11:

- 154h Tuberculum infraglenoidale
- 154i Cavitas glenoidalis

## A05/2, A11, A13:

- 154k Processus coracoideus
- 154l Margo medialis
- 154m Facies costalis
- 154n Incisura scapulae
- 155 Clavicula

## A05/2, A11:

- 155a Tuberculum conoideum
- 155b Extremitas acromialis

## A05/2, A11, A13:

- 155c Extremitas sternalis

## A05/2, A11, A13:

- 154 Scapula
- 154a Spine of scapula
- 154b Acromion
- 154c Supraspinous fossa
- 154d Infraspinous fossa
- 154e Superior angle
- 154f Inferior angle
- 154g Lateral border

## A05/2, A11:

- 154h Infraglenoid tubercle
- 154i Glenoid cavity

## A05/2, A11, A13:

- 154k Coracoid process
- 154l Medial border
- 154m Costal surface
- 154n Suprascapular notch
- 155 Clavicle

## A05/2, A11:

- 155a Conoid tubercle
- 155b Acromial end

## A05/2, A11, A13:

- 155c Sternal end

**Pars libera membri superioris / Free Part of upper limb / Armskelett / Esqueleto del brazo / Squelette du bras / Esqueleto do braço / Scheletro del braccio / Свободная часть верхней конечности / 上肢自由部**

## A05/2, A11, A13:

- 156 Humerus
- 156a Caput humeri

## A05/2, A11:

- 156b Collum anatomicum

## A05/2, A11, A13:

- 156c Corpus humeri
- 156d Tuberculum majus
- 156e Tuberculum minus
- 156f Sulcus intertubercularis
- 156g Tuberositas deltoidea
- 156h Facies anteromedialis
- 156i Facies anterolateralis

## A05/2, A11:

- 156k Fossa olecrani
- 156l Fossa coronoidea
- 156m Fossa radialis
- 156n Epicondylus medialis
- 156o Sulcus nervi ulnaris
- 156p Epicondylus lateralis
- 156q Capitulum humeri
- 156r Trochlea humeri

## A05/2, A11, A13:

- 157 Ulna
- 157a Olecranon

## A05/2, A11, A13:

- 156 Humerus
- 156a Head
- A05/2, A11:
- 156b Anatomical neck

## A05/2, A11, A13:

- 156c Shaft of humerus
- 156d Greater tubercle
- 156e Lesser tubercle
- 156f Intertubercular sulcus
- 156g Deltoid tuberosity
- 156h Anteromedial surface
- 156i Anterolateral surface

## A05/2, A11:

- 156k Olecranon fossa
- 156l Coronoid fossa
- 156m Radial fossa
- 156n Medial epicondyle
- 156o Groove of ulnar nerve
- 156p Lateral epicondyle
- 156q Capitulum
- 156r Trochlea

## A05/2, A11, A13:

- 157 Ulna
- 157a Olecranon

# A05/2, A11, A13 (1020158, 1020173, 1020176)

## A05/2, A11:

- 157b Incisura trochlearis
- 157c Incisura radialis
- 157d Processus coronoideus

## A05/2, A11, A13:

- 157e Tuberositas ulnae
- 157f Caput ulnae
- 157g Circumferentia articularis
- 157h Processus styloideus ulnae
- 158 Radius

## A05/2, A11:

- 158a Caput radii
- 158b Collum radii

## A05/2, A11, A13:

- 158c Corpus radii

## A05/2, A11:

- 158d Circumferentia articularis

## A05/2, A11, A13:

- 158e Tuberositas radii
- 158f Incisura ulnaris
- 158g Processus styloideus radii
- 158h Facies articularis carpalis
- 158i Facies posterior
- 158k Facies anterior

## A05/2, A11, A13:

- 159 Os scaphoideum
- 160 Os lunatum
- 161 Os triquetrum
- 162 Os pisiforme
- 163 Os trapezium
- 164 Os trapezoideum
- 165 Os capitatum
- 166 Os hamatum
- 166a Hamulus ossis hamati
- 167 Ossa metacarpi I-V
- 167a Os metacarpale pollicis
- 168 Phalanx proximalis indicis
- 168a Basis phalangis
- 168b Corpus phalangis
- 168c Caput phalangis
- 168d Phalanx proximalis pollicis
- 168e Phalanx distalis pollicis
- 169 Phalanx media indicis
- 170 Phalanx distalis indicis

## A05/2, A11:

- 157b Trochlear notch
- 157c Radial notch
- 157d Coronoid process

## A05/2, A11, A13:

- 157e Tuberosity of ulnae
- 157f Head
- 157g Articular circumference
- 157h Ulnar styloid process
- 158 Radius

## A05/2, A11:

- 158a Head
- 158b Neck

## A05/2, A11, A13:

- 158c Shaft

## A05/2, A11:

- 158d Articular circumference

## A05/2, A11, A13:

- 158e Radial tuberosity
- 158f Ulnar notch
- 158g Radial styloid process
- 158h Carpal articular surface
- 158i Posterior surface
- 158k Anterior surface

## A05/2, A11, A13:

- 159 Scaphoid
- 160 Lunate
- 161 Triquetrum
- 162 Pisiform
- 163 Trapezium
- 164 Trapezoid
- 165 Capitate
- 166 Hamate
- 166a Hook of hamate
- 167 Metacarpals I-V
- 167a Metacarpal of thumb
- 168 Proximal phalanx of index finger
- 168a Base of phalanx
- 168b Shaft of phalanx
- 168c Head of phalanx
- 168d Proximal phalanx of thumb
- 168e Distal phalanx of thumb
- 169 Middle phalanx of index finger
- 170 Distal phalanx of index finger

## Cingulum membri inferioris / Pelvic Girdle / Beckengürtel / Cinto pelvico / Ceinture pelvienne / Cinto pélvico / Cintura pelvica / Тазовый пояс / 骨盆带

### A05/2, A11, A13:

- 171 Os coxae
- 172 Corpus ossis ilii
- 173 Corpus ossis pubis

### A05/2, A11, A13:

- 171 Hip bone
- 172 Body of ilium
- 173 Body of pubis



# A05/2, A11, A13 (1020158, 1020173, 1020176)

174 Corpus ossis ischii  
175 Crista iliaca  
175a Labium externum  
175b Linea intermedia  
175c Labium internum  
175d Spina iliaca anterior superior  
175e Spina iliaca anterior inferior  
175f Spina iliaca posterior superior  
175g Spina iliaca posterior inferior  
175h Tuberositas iliaca  
176 Fossa iliaca  
177 Linea glutea anterior  
178 Linea glutea inferior  
179 Linea arcuata

## A05/2, A11:

180 Facies lunata  
180a Incisura acetabuli  
180b Fossa acetabuli

## A05/2, A11, A13:

181 Spina ischiadica  
182 Tuber ischiadicum  
183 Foramen obturatum  
184 Incisura ischiadica major  
185 Incisura ischiadica minor  
186 Tuberculum pubicum  
187 Pecten ossis pubis  
188 Eminentia iliopubica

174 Body of ischium  
175 Iliac crest  
175a Outer lip  
175b Intermediate zone  
175c Inner lip  
175d Anterior superior iliac spine  
175e Anterior inferior iliac spine  
175f Posterior superior iliac spine  
175g Posterior inferior iliac spine  
175h Iliac tuberosity  
176 Iliac fossa  
177 Anterior gluteal line  
178 Inferior gluteal line  
179 Arcuate line

## A05/2, A11:

180 Lunate surface  
180a Acetabular notch  
180b Acetabular fossa

## A05/2, A11, A13:

181 Ischial spine  
182 Ischial tuberosity  
183 Obturator foramen  
184 Greater sciatic notch  
185 Lesser sciatic notch  
186 Pubic tubercle  
187 Pecten pubis  
188 Iliopubic ramus

## A05/2, A11, A13:

189 Femur

## A05/2, A11:

189a Caput femoris  
189b Fovea capitis femoris  
189c Collum femoris

## A05/2, A11, A13:

189d Trochanter major

## A05/2, A11:

189e Fossa trochanterica

## A05/2, A11, A13:

189f Linea intertrochanterica  
189g Crista intertrochanterica  
189h Trochanter minor  
189i Linea pectinea  
189k Linea aspera  
189l Facies poplitea  
189m Condylus medialis  
189n Epicondylus medialis  
189o Condylus lateralis  
189p Epicondylus lateralis  
189q Facies patellaris  
189r Fossa intercondylaris

## A05/2, A11, A13:

189 Femur

## A05/2, A11:

189a Head  
189b Fovea for ligament of head  
189c Neck

## A05/2, A11, A13:

189d Greater trochanter

## A05/2, A11:

189e Trochanteric fossa

## A05/2, A11, A13:

189f Intertrochanteric line  
189g Intertrochanteric crest  
189h Lesser trochanter  
189i Pectineal line  
189k Linea aspera  
189l Popliteal surface  
189m Medial condyle  
189n Medial epicondyle  
189o Lateral condyle  
189p Lateral epicondyle  
189q Patellar surface  
189r Intercondylar fossa

# A05/2, A11, A13 (1020158, 1020173, 1020176)

## A05/2, A11:

- 190 Patella
- 190a Basis patellae
- 190b Apex patellae
- 190c Facies anterior

## A05/2, A11, A13:

- 190d Facies articularis
- 191 Tibia
- 191a Condylus medialis
- 191b Condylus lateralis
- 191c Facies articularis fibularis

## A05/2, A11:

- 191d Tuberculum intercondylare mediale
- 191e Tuberculum intercondylare laterale
- 191f Area intercondylaris anterior
- 191g Area intercondylaris posterior

## A05/2, A11, A13:

- 191h Foramen nutricium

## A05/2, A11:

- 191i Tuberositas tibiae

## A05/2, A11, A13:

- 191k Facies medialis
- 191l Facies lateralis
- 191m Facies posterior
- 191n Linea musculi solei
- 191o Margo medialis
- 191p Margo anterior
- 191q Margo interosseus
- 191r Malleolus medialis
- 191s Sulcus malleolaris
- 191t Incisura fibularis
- 191u Facies articularis inferior
- 191w Facies articularis malleoli medialis
- 192 Fibula
- 192a Caput fibulae
- 192b Facies articularis capitis fibulae
- 192c Apex capitis fibulae
- 192d Crista medialis
- 192e Margo interosseus
- 192f Margo anterior
- 192g Margo posterior
- 192h Facies medialis
- 192i Facies lateralis
- 192k Facies posterior
- 192l Malleolus lateralis

## A05/2:

- 192m Facies articularis malleoli lateralis

## A05/2, A11, A13:

- 192n Fossa malleoli lateralis

## A05/2, A11:

- 190 Patella
- 190a Base of patella
- 190b Apex of patella
- 190c Anterior surface

## A05/2, A11, A13:

- 190d Articular surface
- 191 Tibia
- 191a Medial condyle
- 191b Lateral condyle
- 191c Fibular articular facet

## A05/2, A11:

- 191d Medial intercondylar tubercle
- 191e Lateral intercondylar tubercle
- 191f Anterior intercondylar area
- 191g Posterior intercondylar area

## A05/2, A11, A13:

- 191h Nutrient foramen

## A05/2, A11:

- 191i Tibial tuberosity

## A05/2, A11, A13:

- 191k Medial surface
- 191l Lateral surface
- 191m Posterior surface
- 191n Soleal line
- 191o Medial border
- 191p Anterior border
- 191q Interosseous border
- 191r Medial malleolus
- 191s Malleolar groove
- 191t Fibular notch
- 191u Inferior articular surface
- 191w Articular facet
- 192 Fibula
- 192a Head
- 192b Articular facet
- 192c Apex of head
- 192d Medial crest
- 192e Interosseous border
- 192f Anterior border
- 192g Posterior border
- 192h Medial surface
- 192i Lateral surface
- 192k Posterior surface
- 192l Lateral malleolus

## A05/2:

- 192m Articular facet

## A05/2, A11, A13:

- 192n Malleolar fossa

## Pes / Foot / Fuß / Pie / PÉ / Pied / Piede / Crona / 足

### A05/2, A11, A13:

- 193 Talus
- 193a Caput tali

### A05/2, A11, A13:

- 193 Talus
- 193a Head

# A05/2, A11, A13 (1020158, 1020173, 1020176)

193b	Collum tali	193b	Neck
193c	Corpus tali	193c	Body
193d	Trochlea tali	193d	Trochlea of tali
193e	Processus lateralis tali	193e	Lateral process
193f	Processus posterior tali	193f	Posterior process
194	Calcaneus	194	Calcaneus
194a	Tuber calcanei	194a	Calcaneal tuberosity
194b	Processus medialis tuberis calcanei	194b	Medial process
194c	Processus lateralis tuberis calcanei	194c	Lateral process
194d	Sulcus tendinis musculi flexoris hallucis longi	194d	Groove for tendon of flexor hallucis longus
194e	Sustentaculum tali	194e	Sustentaculum tali
194f	Trochlea fibularis	194f	Fibular trochlea
195	Os naviculare	195	Navicular
195a	Tuberositas ossis navicularis	195a	Tuberosity
196	Os cuneiforme mediale	196	Medial cuneiform
197	Os cuneiforme intermedium	197	Intermediate cuneiform
198	Os cuneiforme laterale	198	Lateral cuneiform
199	Os cuboideum	199	Cuboid
199a	Tuberositas ossis cuboidei	199a	Tuberosity
199b	Sulcus tendinis musculi fibularis longi	199b	Groove for tendon of fibularis longus
200	Ossa metatarsi I-V	200	Metatarsals I-V
200a	Basis ossis metatarsi	200a	Base
200b	Corpus ossis metatarsi	200b	Shaft
200c	Caput ossis metatarsi	200c	Head
201	Tuberositas ossis metatarsi primi (I)	201	Tuberosity of first metatarsal bone (I)
202	Tuberositas ossis metatarsi quinti (V)	202	Tuberosity of fifth metatarsal bone (V)
203	Phalanx proximalis	203	Proximal phalanx
204	Phalanx media	204	Middle phalanx
205	Phalanx distalis	205	Distal phalanx
206	Ossa sesamoidea	206	Sesamoid bones

## MUSCULI / MUSCLES / MUSKELN / MÚSCULOS / MUSCLES / MÚSCULOS / MUSCOLI / Мышцы / 肌肉

**Origins: red, Insertions: blue / Ursprünge: rot, Ansätze: blau / Orígenes: rojo, Inserciones: azul / Origines : rouge, Insertions : bleu / Origens: vermelho, Inserções: azul / Origini rosse, Attaccature blu**

## Cranium / Skull / Schädel / Cráneo / Crânio / Crâne / Cranio / Чепен / 头骨

### A05/2, A11, A13:

- 1 M. temporalis
- 2 M. corrugator supercilii
- 3 M. orbicularis oculi
- 3a Pars orbitalis
- 3b Pars profunda
- 4 M. nasalis
- 5 M. depressor septi nasi
- 6 M. levator labii superioris alaeque nasi
- 7 M. zygomaticus major
- 8 M. zygomaticus minor
- 10 M. levator anguli oris
- 11 M. buccinator
- 12 M. masseter
- 14 M. depressor anguli oris
- 15 M. depressor labii inferioris
- 16 M. mentalis

### A05/2, A11, A13:

- 1 Temporalis
- 2 Corrugator supercilii
- 3 Orbicularis oculi
- 3a Orbital part
- 3b Deep part
- 4 Nasalis
- 5 Depressor septi nasi
- 6 Levator labii superioris alaeque nasi
- 7 Zygomaticus major
- 8 Zygomaticus minor
- 10 Levator anguli oris
- 11 Buccinator
- 12 Masseter
- 14 Depressor anguli oris
- 15 Depressor labii inferioris
- 16 Mentalis

# A05/2, A11, A13 (1020158, 1020173, 1020176)

17	M. pterygoideus lateralis	17	Lateral pterygoid
18	M. pterygoideus medialis	18	Medial pterygoid
19	Platysma	19	Platysma
20	M. sternocleidomastoideus	20	Sternocleidomastoid
21	M. splenius capitis	21	Splenius capitis
23	M. digastricus	23	Digastric
24	M. occipitofrontalis, venter occipitalis	24	Occipitofrontalis, frontal belly
25	M. trapezius	25	Trapezius
26	M. semispinalis capitis	26	Semispinalis capitis
27	M. rectus capitis posterior minor	27	Rectus capitis posterior minor
28	M. obliquus capitis superior	28	Obliquus capitis superior
29	M. rectus capitis posterior major	29	Rectus capitis posterior major
30	M. rectus capitis lateralis	30	Rectus capitis lateralis
31	M. rectus capitis anterior	31	Rectus capitis anterior
32	M. longus capitis	32	Longus capitis
33a	M. styloglossus	33a	Styloglossus
33b	M. stylohyoideus	33b	Stylohyoid
33c	M. stylopharyngeus	33c	Stylopharyngeus
34	M. levator veli palatini	34	Levator veli palatini
35	M. tensor veli palatini	35	Tensor veli palatini
36	M. mylohyoideus	36	Mylohyoid
37a	M. genioglossus	37a	Genioglossus
37b	M. hyoglossus	37b	Hyoglossus
37c	M. constrictor pharyngis medius	37c	Middle constrictor
38	M. geniohyoideus	38	Geniohyoid

## Columna vertebralis et Thorax / Vertebral column and Thorax / Wirbelsäule und Brustkorb / Columna vertebral y caja torácica / Colonne vertébrale et thorax / Coluna vertebral e tórax / Colonna vertebrale e gabbia toracica / Позвоночный столб и грудная клетка / 脊柱和胸椎

### A05/2, A11, A13:

39	M. sternohyoideus	39	Sternohyoid
40	M. omohyoideus	40	Omohyoid
41	M. sternothyroideus	41	Sternothyroid
42	M. thyrohyoideus	42	Thyrohyoid
43	M. obliquus capitis inferior	43	Obliquus capitis inferior
44	M. splenius cervicis	44	Splenius cervicis
45	M. longus colli	45	Longus colli
46a	M. scalenus anterior	46a	Scalenus anterior
46b	M. scalenus medius	46b	Scalenus medius
46c	M. scalenus posterior	46c	Scalenus posterior
47	M. latissimus dorsi	47	Latissimus dorsi
48	M. rhomboideus major	48	Rhomboid major
49	M. rhomboideus minor	49	Rhomboid minor
50	M. levator scapulae	50	Levator scapulae
51	M. serratus anterior	51	Serratus anterior
52	M. serratus posterior superior	52	Serratus posterior superior

## Yellow points / Gelbe Punkte / Puntos amarillos / points jaunes / Pontos amarelos / Punti gialli / :

53	M. iliocostalis	53	Iliocostalis
	M. iliocostalis lumborum:		Iliocostalis lumborum:

### Origin / Ursprung / Origen / origine / Origem / Origine:

Facies dorsalis ossis sacri et labium externum  
cristae iliacae

Dorsal surface of sacrum and outer lip of  
iliac crest

# A05/2, A11, A13 (1020158, 1020173, 1020176)

## Insertion / Ansatz / Inserción / Insertion / Inserção / Attaccatura:

Anguli costarum V - XII

Angles of ribs 5 -12

M. iliocostalis thoracis:

Iliocostalis thoracis:

## Origin / Ursprung / Origen / origine / Origem / Origine:

Costae XII - VII

Ribs 12 - 7

## Insertion / Ansatz / Inserción / Insertion / Inserção / Attaccatura:

Costae VI - I

Ribs 6 - 1

M. iliocostalis cervicis:

Iliocostalis cervicis:

## Origin / Ursprung / Origen / origine / Origem / Origine:

Costae VII - III

Ribs 7 - 3

## Insertion / Ansatz / Inserción / Insertion / Inserção / Attaccatura:

Tubercula posteriora processuum transversorum vertebrarum cervicalium medialium

Posterior tubercles of transverse processes of middle cervical vertebrae

## Green points / Grüne Punkte / Puntos verdes / points verts / Pontos verdes / Punti verdi:

54 M. longissimus

54 Longissimus

M. longissimus thoracis:

Longissimus thoracis:

## Origin / Ursprung / Origen / origine / Origem / Origine:

Facies dorsalis ossis sacri et processus spinosi vertebrarum lumbalium et processus transversi vertebrarum thoracicarum inferiorum

Dorsal surface of sacrum and spinous processes of lumbar vertebrae and transverse processes of inferior thoracic vertebrae

## Insertion / Ansatz / Inserción / Insertion / Inserção / Attaccatura:

Processus accessorii vertebrarum lumbalium et processus transversi vertebrae thoracicae, costae inter angulos et tubercula

Accessory processes of lumbar vertebrae and transverse processes of thoracic vertebrae, ribs between angles and tubercles

M. longissimus cervicis:

Longissimus cervicis:

## Origin / Ursprung / Origen / origine / Origem / Origine:

Processus transversi vertebrarum thoracicarum cranialium

Transverse processes of cranial thoracic vertebrae

## Insertion / Ansatz / Inserción / Insertion / Inserção / Attaccatura:

Tubercula posteriora processuum transversorum vertebrarum cervicalium superiorum et medialium

Posterior tubercles of transverse processes of superior and middle cervical vertebrae

M. longissimus capitis:

Longissimus capitis:

## Origin / Ursprung / Origen / origine / Origem / Origine:

Processus transversi vertebrarum thoracicarum superiorum, vertebrae cervicales mediales et inferiores

Transverse processes of superior thoracic vertebrae, middle and inferior cervical vertebrae

## Insertion / Ansatz / Inserción / Insertion / Inserção / Attaccatura:

Processus mastoideus ossis temporalis

Mastoid process of temporal bone

55a M. spinalis thoracis

55a Spinalis thoracis

55b M. spinalis cervicis

55b Spinalis cervicis

55c M. spinalis capitis

55c Spinalis capitis

56 Mm. multifidi

56 Multifidus

57 M. pectoralis major

57 Pectoralis major

57a Pars clavicularis

57a Clavicular head

57b Pars sternocostalis

57b Sternocostal head

57c Pars abdominalis

57c Abdominal part

# A05/2, A11, A13 (1020158, 1020173, 1020176)

58	M. pectoralis minor	58	Pectoralis minor
59	M. subclavius	59	Subclavius
60	M. serratus posterior inferior	60	Serratus posterior inferior
61	Mm. intercostales externi	61	External intercostal muscle
62	Mm. intercostales interni	62	Internal intercostal muscle
63	M. transversus thoracis	63	Transversus thoracis
64	M. rectus abdominis	64	Rectus abdominis
66	M. obliquus externus abdominis	66	External oblique
67	M. obliquus internus abdominis	67	Internal oblique
68	M. transversus abdominis	68	Transversus abdominis
69	M. quadratus lumborum	69	Quadratus lumborum
70	M. coccygeus	70	Coccygeus

## Cingulum membri superioris / Shoulder Girdle / Schultergürtel / Cintura escapular / Ceinture scapulaire / Cinto escapular / Cingolo scapolare

### A05/2, A11, A13:

72	M. deltoideus	72	Deltoid
73	M. supraspinatus	73	Supraspinatus
74	M. infraspinatus	74	Infraspinatus
75	M. teres minor	75	Teres minor
76	M. teres major	76	Teres major
77	M. subscapularis	77	Subscapularis
78	M. biceps brachii	78	Biceps brachii
78a	Caput longum	78a	Long head
78b	Caput breve	78b	Short head
79	M. coracobrachialis	79	Coracobrachialis

## Pars libera membri superioris / Free Part of upper limb / Armskelett / Esqueleto del brazo / Squelette du bras / Esqueleto do braço / Scheletro del braccio

### A05/2, A11, A13:

80	M. brachialis	80	Brachialis
81	M. triceps brachii	81	Triceps brachii
81a	Caput longum	81a	Long head
81b	Caput laterale	81b	Lateral head
81c	Caput mediale	81c	Medial head
82	M. anconeus	82	Anconeus
83	M. pronator teres	83	Pronator teres
83a	Caput humerale	83a	Humeral head
83b	Caput ulnare	83b	Ulnar head
84	M. brachioradialis	84	Brachioradialis
85	M. extensor carpi radialis longus	85	Extensor carpi radialis longus
86	M. extensor carpi radialis brevis	86	Extensor carpi radialis brevis
87	M. extensor digitorum	87	Extensor digitorum
88	M. extensor digiti minimi	88	Extensor digiti minimi
89	M. extensor carpi ulnaris	89	Extensor carpi ulnaris
89a	Caput humerale	89a	Humeral head
89b	Caput ulnare	89b	Ulnar head
90	M. flexor carpi radialis	90	Flexor carpi radialis
91	M. palmaris longus	91	Palmaris longus
92	M. flexor carpi ulnaris	92	Flexor carpi ulnaris
92a	Caput humerale	92a	Humeral head
92b	Caput ulnare	92b	Ulnar head
93	M. flexor digitorum superficialis	93	Flexor digitorum superficialis

# A05/2, A11, A13 (1020158, 1020173, 1020176)

93a Caput humeroulnare  
93b Caput radiale  
94 M. flexor digitorum profundus  
95 M. flexor pollicis longus  
96 M. pronator quadratus  
97 M. supinator  
98 M. abductor pollicis longus  
99 M. extensor pollicis brevis  
100 M. extensor pollicis longus  
101 M. extensor indicis

93a Humero-ulnar head  
93b Radial head  
94 Flexor digitorum profundus  
95 Flexor pollicis longus  
96 Pronator quadratus  
97 Supinator  
98 Abductor pollicis longus  
99 Extensor pollicis brevis  
100 Extensor pollicis longus  
101 Extensor indicis

## Manus / Hand / Hand / Mano / Main / Mão / Mano

### A05/2, A11, A13:

102 M. abductor pollicis brevis  
103 M. flexor pollicis brevis  
104 M. opponens pollicis  
105 M. adductor pollicis, caput obliquum  
105a M. adductor pollicis, caput transversum  
106 M. abductor digiti minimi  
107 M. flexor digiti minimi brevis  
108 M. opponens digiti minimi  
109 Mm. interossei dorsales  
110 Mm. interossei palmares

### A05/2, A11, A13:

102 Abductor pollicis brevis  
103 Flexor pollicis brevis  
104 Opponens pollicis  
105 Adductor pollicis, Oblique head  
105a Adductor pollicis, Transverse head  
106 Abductor digiti minimi  
107 Flexor digiti minimi brevis  
108 Opponens digiti minimi  
109 Dorsal interossei  
110 Palmar interossei

### A05/2, A11, A13:

111 M. iliopsoas  
111a M. iliacus  
111b M. psoas major  
112 M. gluteus maximus  
113 M. gluteus medius  
114 M. gluteus minimus  
115 M. tensor fasciae latae  
116 M. piriformis  
117 M. obturatorius internus  
118 M. gemellus superior  
119 M. gemellus inferior  
120 M. quadratus femoris  
121 M. sartorius

### A05/2, A11, A13:

111 Iliopsoas  
111a Iliacus  
111b Psoas major  
112 Gluteus maximus  
113 Gluteus medius  
114 Gluteus minimus  
115 Tensor fasciae latae  
116 Piriformis  
117 Obturator internus  
118 Gemellus superior  
119 Gemellus inferior  
120 Quadratus femoris  
121 Sartorius

### A05/2, A11, A13:

122 Ligamentum patellae (M. quadriceps femoris)  
122a M. rectus femoris  
122b M. vastus lateralis  
122c M. vastus intermedius  
122d M. vastus medialis  
123 M. articularis genus  
124 M. pectineus  
125 M. adductor longus  
126 M. adductor brevis

### A05/2, A11, A13:

122 Patellar ligament (Quadriceps femoris)  
122a Rectus femoris  
122b Vastus lateralis  
122c Vastus intermedius  
122d Vastus medialis  
123 Articularis genus  
124 Pectineus  
125 Adductor longus  
126 Adductor brevis

## A05/2, A11, A13 (1020158, 1020173, 1020176)

127	M. adductor magnus	127	Adductor magnus
128	M. gracilis	128	Gracilis
129	M. obturatorius externus	129	Obturator externus
130	M. biceps femoris	130	Biceps femoris
130a	Caput longum	130a	Long head
130b	Caput breve	130b	Short head
131	M. semitendinosus	131	Semitendinosus
132	M. semimembranosus	132	Semimembranosus
133	M. tibialis anterior	133	Tibialis anterior
134	M. extensor digitorum longus	134	Extensor digitorum longus
135	M. fibularis tertius (M. peroneus tertius)	135	Fibularis tertius (Peroneus tertius)
136	M. extensor hallucis longus	136	Extensor hallucis longus
137	M. fibularis longus (M. peroneus longus)	137	Fibularis longus (Peroneus longus)
138	M. fibularis brevis (M. peroneus brevis)	138	Fibularis brevis (Peroneus brevis)
139	M. triceps surae	139	Triceps surae
139a	M. gastrocnemius, caput laterale	139a	Gastrocnemius, lateral head
139b	M. gastrocnemius, caput mediale	139b	Gastrocnemius, medial head
139c	M. soleus	139c	Soleus
140	M. plantaris	140	Plantaris
141	M. popliteus	141	Popliteus
142	M. tibialis posterior	142	Tibialis posterior
143	M. flexor digitorum longus	143	Flexor digitorum longus
144	M. flexor hallucis longus	144	Flexor hallucis longus

### A05/2, A11, A13:

145	M. extensor hallucis brevis	145	Extensor hallucis brevis
146	M. extensor digitorum brevis	146	Extensor digitorum brevis
147	M. abductor hallucis	147	Abductor hallucis
148	M. flexor hallucis brevis	148	Flexor hallucis brevis
149	M. adductor hallucis	149	Adductor hallucis
149a	Caput obliquum	149a	Oblique head
149b	Caput transversum	149b	Transverse head
150	M. abductor digiti minimi	150	Abductor digiti minimi
151	M. flexor digiti minimi brevis	151	Flexor digiti minimi brevis
152	M. flexor digitorum brevis	152	Flexor digitorum brevis
153	M. quadratus plantae (M. flexor accessorius)	153	Quadratus plantae (Flexor accessorius)
154	Mm. interossei dorsales	154	Dorsal interossei
155	Mm. interossei plantares	155	Plantar interossei

### Pelvis / Pelvis / Becken / Pelvis / Bassin / Pelve / Bacino

#### A05/2, A11, A13:

156	M. transversus perinei profundus	156	Deep transverse perineal muscle
157	M. transversus perinei superficialis	157	Superficial transverse perineal muscle
158	M. ischiocavernosus	158	Ischiocavernosus
159	M. levator ani	159	Levator ani









# 3B Scientific

A worldwide group of companies



**3B Scientific GmbH**

**Rudorffweg 8 • 21031 Hamburg • Germany**

**Tel.: + 49-40-73966-0 • Fax: + 49-40-73966-100**

**[www.3bscientific.com](http://www.3bscientific.com) • [3b@3bscientific.com](mailto:3b@3bscientific.com)**

© Copyright 1986 / 1996 / 2000 / 2016 for instruction manual and design  
of product: 3B Scientific GmbH, Germany